

## A Morphologically Unusual *Echinococcus granulosus* (G1 Genotype) Cyst in a Cow from Kurdistan - Iraq

Hama AA<sup>1</sup>, Hassan ZI<sup>2</sup>, Salih Mero WM<sup>2</sup>, Interisano M<sup>3</sup>, Boufana B<sup>4,\*</sup> and Casulli A<sup>3</sup>

<sup>1</sup>Department of Nursing, Halabja Technical Institute, Sulaimani Polytechnic University, Kurdistan region, Iraq <sup>2</sup>Department of Biology, Faculty of Science, Zakho University, Kurdistan region, Iraq

<sup>3</sup>Department of Infectious, Parasitic and Immuno-mediated Diseases, Istituto Superiore di Sanità, Viale Regina Elena, Rome, Italy

<sup>4</sup>Department of Zoology, University of Benghazi, P.O. Box 1308, Benghazi, Libya

\*Corresponding author: Boufana B, Department of Zoology, University of Benghazi, P.O. Box 1308, Benghazi, Libya, Tel: +39 06 4990 2670; E-mail: [bboufana@yahoo.com](mailto:bboufana@yahoo.com)

Rec date: Sep 10, 2015; Acc date: Sep 28, 2015; Pub date: Sep 30, 2015

Copyright: © 2015 Hama AA, et al. This is an open-access article distributed under the terms of the Creative Commons Attribution License, which permits unrestricted use, distribution and reproduction in any medium, provided the original author and source are credited.

### Abstract

Cystic (CE) and alveolar (AE) echinococcosis caused by the metacestode larval stage of *Echinococcus granulosus* sensu lato and *Echinococcus multilocularis* respectively are globally distributed zoonotic infections of public health importance. Molecular techniques have proven to be invaluable tools in the study of *Echinococcus* species. However, prior to the advent of DNA approaches and their routine application, morphological identification of *E. multilocularis* was reported from aberrant intermediate hosts such as cattle from various geographical locations. During a routine veterinary inspection at the Sulaimani Province abattoir (Kurdistan region, Iraq), an unusual echinococcal cyst embedded within a dense stroma resembling an *E. multilocularis* infection was observed in a cow liver. DNA amplification and analysis of a fragment within the cytochrome c oxidase subunit 1 (cox 1) mitochondrial gene revealed that the infection was caused by *Echinococcus granulosus* (G1 genotype). This finding highlights the importance of DNA molecular confirmatory tests to differentiate between cystic and alveolar echinococcosis particularly in areas where the latter disease is rare.

**Keywords:** Alveolar and cystic hydatidosis; *Echinococcus granulosus* G1 genotype; *Echinococcus multilocularis*; Kurdistan-Iraq

### Introduction

Cystic (CE) and alveolar (AE) echinococcosis caused by the metacestode larval stage of *Echinococcus granulosus* sensu lato (s.l.) and *Echinococcus multilocularis* respectively are globally distributed zoonotic infections of public health importance [1]. *E. granulosus* (s.l.) is mainly transmitted within a domestic cycle involving dogs and ungulates as definitive and intermediate hosts, respectively. *E. multilocularis* is perpetuated within a wildlife cycle utilizing foxes as definitive hosts and small rodents such as voles as intermediate hosts. Molecular techniques have proven to be invaluable tools in the study of *Echinococcus* species, not least in elucidating phylogenetic relationships. For example the analysis of mitochondrial and nuclear genes have shown *E. granulosus* (s.l.) to include *E. granulosus* sensu stricto (s.s.) (G1-G3 genotypes), *E. equinus* (G4), *E. ortleppi* (G5) and *E. canadensis* (G6-G10) [2,3]. In addition, *E. felidis* which has been shown to be phylogenetically closely related to *E. granulosus* (s.s.) has been identified as a distinct species [4]. DNA techniques have also included the use of molecular probes for the unambiguous identification of *Echinococcus* species from both tissue and canid faeces [5]. However, prior to the advent of DNA approaches and their routine application, morphological identification of *E. multilocularis* was reported from aberrant intermediate hosts from various geographical locations. For instance, a cyst structure resembling that of *E. multilocularis* was described from cattle liver from Slovenia [6] and Iran [7]. Further to this, 0.05% of cattle and 0.02% of sheep from Romania were reported to harbour *E. multilocularis* cysts [8]. In addition, *E. multilocularis* was identified in 0.0015% (3/209,670) of

cattle from the Carpathian Mountains in Romania [9]. The cysts were described as consisting of numerous vesicular cauliflower-like formations (0.8-2.5 cm in diameter) with continuous proliferation. In this case report we describe and molecularly analyze the causative agent responsible for an unusual case of hydatidosis in a cow from Kurdistan-Iraq and relate our findings to other unusual CE presentations in livestock animals and humans.

### Materials and Methods

During a routine veterinary inspection carried out in June 2014 at the Sulaimani Province abattoir (Kurdistan region, Iraq), an unusual cyst morphologically similar to an *E. multilocularis* lesion was observed in the liver of a 3 and a half year old cow. Microscopical inspection of the cyst fluid was carried out using published methodology [10]. The inner membrane of this cyst was fixed in 75% (v/v) ethanol and couriered to the European Union Reference Laboratory for Parasites (EURLP, Rome, Italy; <http://www.iss.it/crlp/>) for further investigations. Genomic DNA was extracted from ethanol-fixed germinal layer in duplicate using the Wizard Magnetic DNA Purification System for Food (Promega, Madison, WI, USA) according to the manufacturer's instructions. The amplification of a 351 base pair fragment within the cytochrome c oxidase subunit 1 (cox 1) mitochondrial gene was carried out using published protocols [11,12]. Amplified products were commercially sequenced in both directions (BMRg, Padua, Italy) and the generated sequences were examined using Accelrys Gene 2.5 program (Accelrys, Cambridge, UK) and compared against the NCBI database through the use of BLAST algorithm (<http://www.ncbi.nlm.nih.gov/BLAST/>). Amino-acid sequences were inferred from the nucleotide sequences using the

mitochondrial echinoderm and flatworm genetic code [13] using the Accelrys Gene 2.5 program.

## Results

Morphological inspection of the cow liver revealed a hydatid cyst measuring 6 × 8 cm embedded within a dense stroma of thin membranes and somewhat large vesicles (Figure 1) and the examination of the cyst fluid revealed the presence of viable protoscolec. Nucleotide sequence analysis using BLAST algorithm showed that the DNA extracted from the cow hydatid cyst had a 100% identity with the *cox 1* mitochondrial gene of *E. granulosus* G1 genotype (Accession no. KT254117). The nucleotide sequence generated in this study was deposited in GenBank under accession number KR107135.



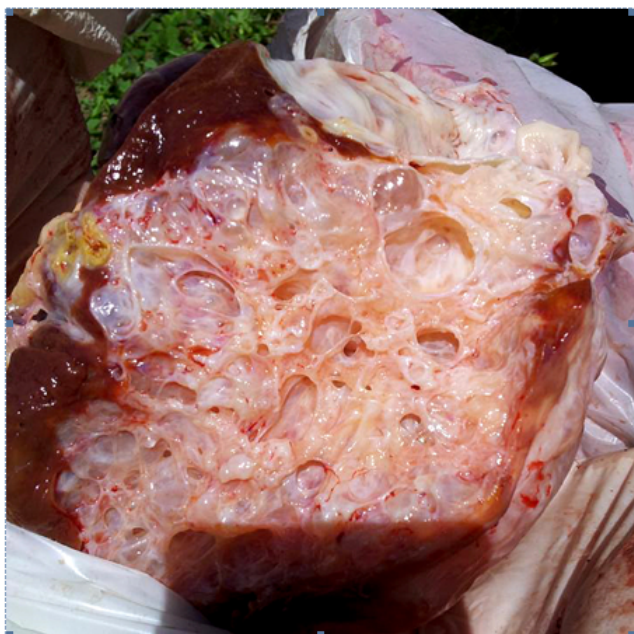

**Figure 1:** Cattle liver from Sulaimani Province, Kurdistan region (Iraq) showing an unusual appearance of a molecularly confirmed *Echinococcus granulosus* (G1 genotype) infection.

## Discussion

In this study we reported an unusual presentation of cystic hydatidosis caused by *E. granulosus* G1 genotype in the liver of a cow from Kurdistan-Iraq. According to information obtained from veterinarians at the Sulaimani Province abattoir, the slaughtered cow had originated from neighboring Iran. Due to the endemicity of hydatidosis in livestock animals in both Iran and Iraq no conclusion could be drawn as to where the hydatid infection in this Kurdistan-Iraqi cow was sustained. Cystic hydatidosis in cattle from Iraq has been reported by several authors, for example prevalence rates of 10.9% and 29.8% cyst fertility have been recorded from Erbil, the regional capital of the Kurdistan autonomous region of Iraq [14].

We speculate that the cyst structure observed in this study may have formed as a result of physical damage that subsequently gave rise to daughter cysts in a similar manner to changes seen to occur in CE2

stage human cysts described in the Informal Working Group on Echinococcosis (WHO-IWGE) standardized classification [15]. A similar hydatid structure to that observed in this study was previously reported from Sichuan, China. Multilocular cysts found in yaks (*Bos grunniens*) were morphologically characterized as *E. multilocularis* but subsequent histologic and molecular analysis confirmed that the infection was caused by *E. granulosus*. The authors concluded that the manifestation of an immune response to *E. granulosus* was responsible for the laminated and germinal membranes continuing to proliferate without limitations [16]. More recently, multivesicular cysts in 2 cows from Turkey morphologically similar to alveolar echinococcosis lesions were molecularly confirmed to have been caused by *E. granulosus* G1 genotype [17].

Reports on the occurrence of *E. multilocularis* cysts in atypical hosts such as bovines that have not been confirmed using molecular DNA investigations are to be viewed with caution particularly in the absence of documented AE cases within the human population and animal intermediate hosts. Necropsy of stray dogs from several Iraqi Provinces have morphologically identified *E. granulosus* as the sole causative agent of canine echinococcosis in Iraq [14,18-20] and epidemiological studies have described cystic hydatidosis from sheep, goats and cattle from various regions [14,21]. To the best of our knowledge no molecular analysis of *Echinococcus* adult tapeworms from Iraqi definitive hosts has to date been conducted.

In terms of human infection, the majority of published reports based almost entirely on hospital records have documented the presence of only CE from several regions of Iraq [22-25]. Further, molecular confirmation of *E. granulosus* G1 genotype has been reported from 12 [26] and 30 [27] surgically confirmed cases from Kurdistan-Iraq as well as from several Iraqi regions, respectively. In contrast, only two human AE cases have been described from Iraq, one from the Zakho district of northern Kurdistan [28] and the other from Basra in the south of the country [29]. Although the presence of *E. multilocularis* in the mountainous areas of northern Iraq that border with a known AE echinococcosis endemic Turkish region cannot be excluded, yet the diagnosis of AE in a 40 year old female farmer from Zakho district, who had never left the region, was largely based on histologic data. It would be of interest to retrospectively examine pathology blocks of this particular case if this were now possible. However, the second *E. multilocularis* case is a recent report of the disease from Basra [29], yet surprisingly the authors did not confirm their diagnosis using DNA-based molecular methods. Careful examination of the published computer tomography (CT) image was carried out by experts within the field (Francesca Tamarozzi and Enrico Brunetti, pers. communication) who concluded that the depicted structure appeared to be similar to a CE3b stage (according to WHO-IWGE classification) of cystic echinococcosis.

An accurate diagnosis of *Echinococcus* at species level in animal hosts is important from an epidemiological point of view. However, misdiagnosis in humans could have an adverse impact on the clinical management of patients. In view of the fact that no DNA-based molecular confirmation was provided, we query whether some of the human AE cases documented outside the distribution range of this disease such as in North Africa [30-32] could be attributed to similar unusual patterns of CE infections.

## Acknowledgements

The authors acknowledge funding from the European Community's Seventh Framework Programme under the grant agreement 602051 (Project HERACLES; <http://www.heracles-fp7.eu/>).

## References

1. McManus DP, Zhang W, Li J, Bartley PB (2003) Echinococcosis. *Lancet* 362: 1295-1304.
2. Nakao M, McManus DP, Schantz PM, Craig PS, Ito A (2007) A molecular phylogeny of the genus *Echinococcus* inferred from complete mitochondrial genomes. *Parasitology* 134: 713-722.
3. Thompson RC (2008) The taxonomy, phylogeny and transmission of *Echinococcus*. *Exp Parasitol* 119: 439-446.
4. Hüttner M, Nakao M, Wassermann T, Siefert L, Boomker JD, et al. (2008) Genetic characterization and phylogenetic position of *Echinococcus felidis* (Cestoda: Taeniidae) from the African lion. *Int J Parasitol* 38: 861-868.
5. McManus DP (2006) Molecular discrimination of taeniid cestodes. *Parasitol Int* 55 Suppl: S31-37.
6. Senk J, Brglez J (1966) Nalaz hidatidoze *Echinococcus multilocularis* veterinorum kod goveda (Finding of hydatidosis *Echinococcus multilocularis* in cattle). *Vet. Glasnik*. 6: 429-432.
7. Afshar A, Amri A, Sabai M, Naghshineh R (1969) Cysts resembling *Echinococcus multilocularis* cysts in a cow in Iran. *Ann Trop Med Parasitol* 63: 499.
8. Olteanu G, Panaitescu D (1984) Echinococcosis-hydatidosis, alveococcosis, coenurosis, cysticercosis and taeniosis in man and animals in Romania. *Central Vet. Labor, Bucuresti*, pp. 1-26.
9. BarabA SS, Bokor E, Feke A, Nemes I, Murai A, et al. (1995) Occurrence and epidemiology of *Echinococcus granulosus* and *E. multilocularis* in the Covasna County, East Carpathian Mountains, Romania. *Parasitol Hung* 28: 43-56.
10. Smyth JD, Barrett NJ (1980) Procedures for testing the viability of human hydatid cysts following surgical removal, especially after chemotherapy. *Trans R Soc Trop Med Hyg* 74: 649-652.
11. Bowles J, Blair D, McManus DP (1992) Genetic variants within the genus *Echinococcus* identified by mitochondrial DNA sequencing. *Mol Biochem Parasitol* 54: 165-173.
12. Casulli A, Interisano M, Sreter T, Chitimia L, Kirkova Z, et al. (2012) Genetic variability of *Echinococcus granulosus sensu stricto* in Europe inferred by mitochondrial DNA sequences. *Infect Genet Evol* 12: 377-383.
13. Nakao M, Sako Y, Yokoyama N, Fukunaga M, Ito A (2000) Mitochondrial genetic code in cestodes. *Mol Biochem Parasitol* 111: 415-424.
14. Saeed I, Kapel C, Saida LA, Willingham L, Nansen P (2000) Epidemiology of *Echinococcus granulosus* in Arbil province, northern Iraq, 1990-1998. *J Helminthol* 74: 83-88.
15. Brunetti E, Kern P, Vuitton DA; Writing Panel for the WHO-IWGE (2010) Expert consensus for the diagnosis and treatment of cystic and alveolar echinococcosis in humans. *Acta Trop* 114: 1-16.
16. Heath DD, Zhang LH, McManus DP (2005) Short report: Inadequacy of yaks as hosts for the sheep dog strain of *Echinococcus granulosus* or for *E. Multilocularis*. *Am J Trop Med Hyg* 72: 289-290.
17. Kul O, Yildiz K (2010) Multivesicular cysts in cattle: characterisation of unusual hydatid cyst morphology caused by *Echinococcus granulosus*. *Vet Parasitol* 170: 162-166.
18. Molan AL, Saida LA (1989) Echinococcosis in Iraq: prevalence of *Echinococcus granulosus* in stray dogs in Arbil Province. *Jpn J Med Sci Biol* 42: 137-141.
19. Molan AL (1993) Epidemiology of hydatidosis and echinococcosis in Theqar Province, southern Iraq. *Jpn J Med Sci Biol* 46: 29-35.
20. Abdullah IA, Jarjees MT (2005) Worm burden, dispersion and egg count of *Echinococcus granulosus* in stray dogs of Mosul City, Iraq. *Raf Jour Sci* 16: 8-13.
21. Al-Abbassy SN, Altaif KI, Jawad AK, Al-Saqr IM (1980) The prevalence of hydatid cysts in slaughtered animals in Iraq. *Ann Trop Med Parasitol* 74: 185-187.
22. Al-Barwari SE, Saeed IS, Khalid W, Al-Harmni KI (1991) Human Hydatidosis in Arbil, N. Iraq. *J Islamic Acad Sci* 4: 330-335.
23. Al-Amran FGY (2008) Surgical experience of 825 patients with thoracic hydatidosis in Iraq. *IJT CVS* 24: 124-128
24. Shehatha J, Alward M, Saxena P, Konstantinov IE (2009) Surgical management of cardiac hydatidosis. *Tex Heart Inst J* 36: 72-73.
25. Elhassani NB, Taha AY (2015) Management of Pulmonary Hydatid Disease: Review of 66 Cases from Iraq. *Case Reports in Clinical Medicine* 4: 77-84
26. Hama AA, Mero WMS, Jubrael JMS (2012) Molecular characterization of *E. granulosus*, first report of sheep strain in Kurdistan-Iraq. 2nd International Conference on Ecological, Environmental and Biological Sciences (EEBS™ 2012). Oct. 13-14, Bali, Indonesia.
27. Baraak MJM (2014) Molecular study on cystic echinococcosis in some Iraqi patients. PhD thesis, University of Baghdad, Iraq.
28. Al-Attar HK, Al-Irhayim B, Al-Habbal MJ (1983) Alveolar hydatid disease of the liver: first case report from man in Iraq. *Ann Trop Med Parasitol* 77: 595-597.
29. Benyan AK, Mahdi NK, Abdul-Amir F, Ubaid O (2013) Second reported case of multilocular hydatid disease in Iraq. *Qatar Med J* 2013: 28-29.
30. Robbana M, Ben Rachid MS, Zitouna MM, Heldt N, Hafsia M (1981) [The first case echinococcus multilocularis in Tunisia (author's transl)]. *Arch Anat Cytol Pathol* 29: 311-312.
31. Zitouna MM, Boubaker S, Dellagi K, Ben Safta Z, Hadj Salah H, et al. (1985) [Alveolar echinococcosis in Tunisia. Apropos of 2 cases]. *Bull Soc Pathol Exot Filiales* 78: 723-728.
32. Maliki M, Mansouri F, Bouhamidi B, Nabih N, Bernoussi Z, et al. (2004) [Hepatic alveolar hydatidosis in Morocco]. *Med Trop (Mars)* 64: 379-380.