

Multiple Syndromic Cleft Palate Baby with Microlissencephaly: Improvement in Health with Orthodontic Feeding Plate and with Love of Her Parents

Beste Kamiloglu*

Department of Orthodontics, Near East University, Cyprus

*Corresponding author: Beste Kamiloglu, Department of Orthodontics, Faculty of Dentistry, Near East University, Cyprus, Tel: 0090392-6802030; E-mail: 59beste@gmail.com

Rec date: Jul 15, 2015, Acc date: Jul 16, 2015, Pub date: Jul 20, 2015

Copyright: © 2015 Kamiloglu B. This is an open-access article distributed under the terms of the Creative Commons Attribution License, which permits unrestricted use, distribution, and reproduction in any medium, provided the original author and source are credited.

Clinical Images



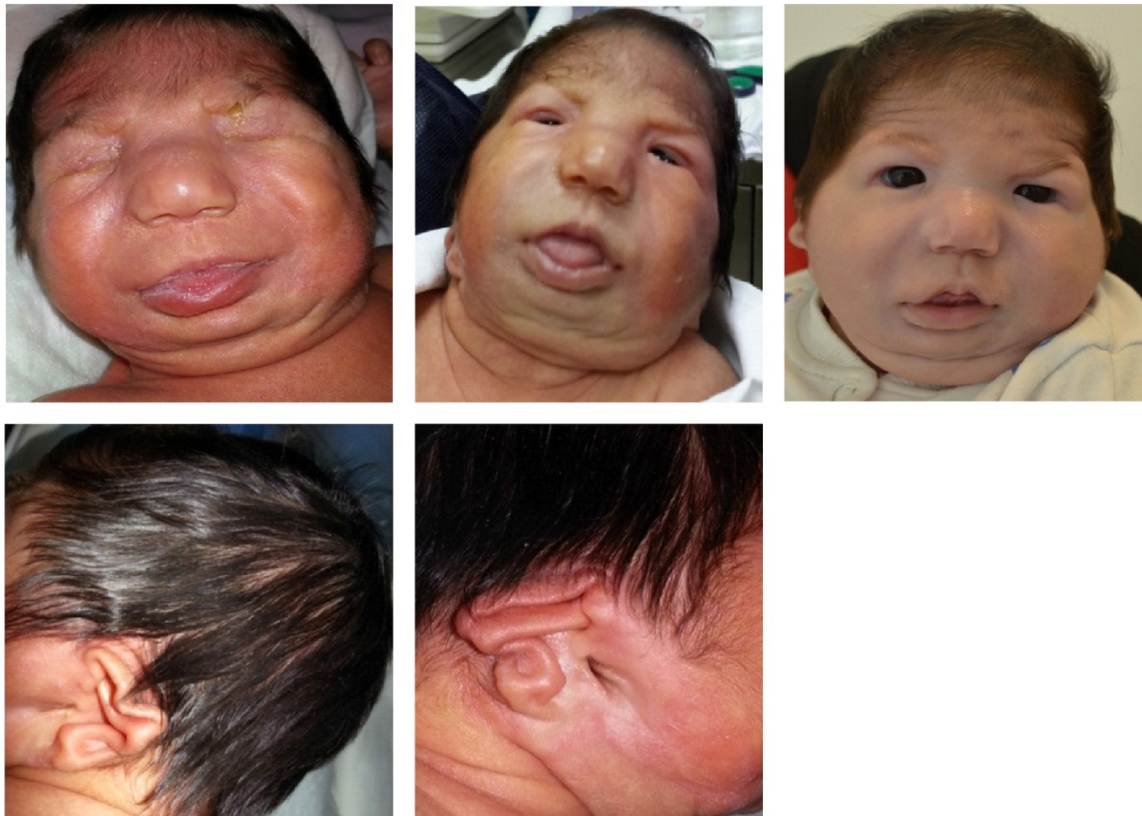

Figure 1: “The image shows five month’s improvement in health of the baby girl who was born with severe multiple syndromes. She had nasogastric feeding till the feeding plate was made at 10 days old. The parent’s approach to the baby with utmost care and love is praiseworthy”.



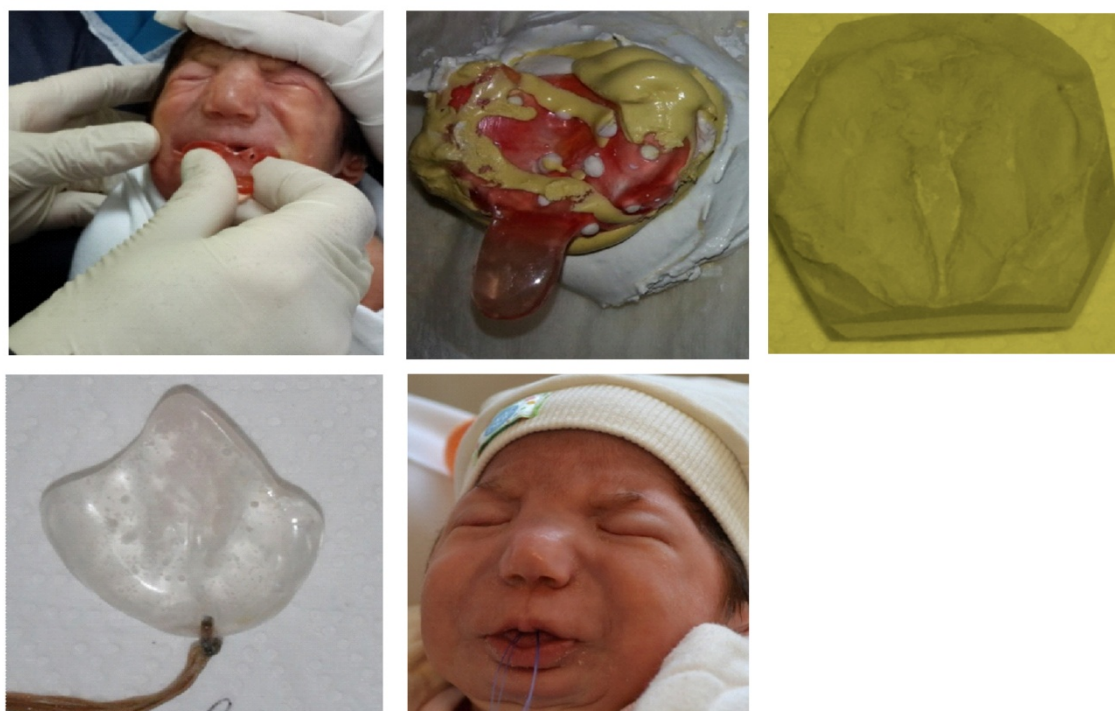

Figure 2: “Stages of the construction of orthodontic feeding plate; impression taking, laboratory phases, feeding plate and application in mouth”.