

Case Report

Journal of Gastrointestinal & Digestive System

Thrombosed Cavo-Portal Hemi-Transposition Salvaged by Digital Subtraction Angiography and Self Expanding Metallic Stent Deployment-Report of First Case and Review of Literature

Selvakumar Naganathan1*, Subash Gupta1 and Harsh Rastogi2

¹Department of Liver Transplantation Surgery, Indraprasta Apollo Hospital, New Delhi, India

²Department of Interventional Radiology, Indraprasta Apollo Hospital, New Delhi, India

*Correspondence author: Selvakumar Naganathan, Junior Consultant, Liver Transplantation surgery, Indraprasta Apollo Hospital, 101, Sangam Appts, West Enclave, Pitampura, 110034, New Delhi, India, Tel: 9871756756; E-mail: ssnsk@ymail.com

Received date: January 24, 2017; Accepted date: April 03, 2017; Published date: April 10, 2017

Copyright: © 2017 Naganathan S, et al. This is an open-access article distributed under the terms of the Creative Commons Attribution License, which permits unrestricted use, distribution, and reproduction in any medium, provided the original author and source are credited.

Abstract

Cavo Portal Hemi-Transposition (CPHT) is a surgical technique used in liver transplantation (LT) to salvage low portal perfusion situations. Although non physiological it is an established surgical technique for over two decades for the aforementioned clinical situation. CPHT also may fail. Our patient was a 6 months old male child with decompensated cirrhosis secondary to extra hepatic biliary atresia. Intraoperatively there was recurrent thrombosis of portal vein anastomosis. Hence portal flow of the graft was salvaged by CPHT. However, in the immediate post-operative period there was thrombosis of CPHT. Emergency angiography and stenting of CPHT was done. At 3 years post LT the child has stable graft function and good quality of life. This is the first case of this kind to be reported in the literature.

Keywords: Living donor; Liver transplantation; Digital subtraction angiography; Self-expanding metallic stent; Cavo-portal hemi transposition

Introduction

Liver transplantation is the gold standard for end stage liver disease [1]. Liver transplantation is of two types based on the organ source. Living Donor Liver Transplantation (LDLT) and Deceased Donor Liver Transplantation (DDLT). Organ shortage has led to the evolution of LDLT [2]. LDLT is a technically challenging operation [3]. In pediatric cases LDLT is the preferred modality. Problems specific to pediatric LDLT are large for size graft and higher incidence of Hepatic Artery Thrombosis (HAT) [4]. Various refinements in techniques have been described to avoid these complications. We describe one such case which we encountered 3 years ago. Secondary too large for size graft there was recurrent PVT. Hence CPHT was done. But CPHT also got thrombosed in the immediate post-operative period. This was salvaged by Digital Subtraction Angiography (DSA) and selfexpanding metallic stent (SEMS). At 3 years post transplantation the child is having good graft function. Till today there is no case report of this sort in the literature. We wanted to report this case because of its novelty.

Case Report

Recipient and donor evaluation

Our patient was 6 months old male child born out of nonconsanguineous parents via Lower section caesarean section (LSCS) in view of breach presentation. He had jaundice in the neonatal period which was progressively deepening. He had acholic stools with turmeric colored urine. Ultrasonography (USG) liver Doppler showed enlarged nodular liver with multiple collaterals, gall bladder and common bile duct could not be visualized, mild ascites, splenomegaly and umbilical hernia. Portal vein diameter was 5 mm. Hydroxy Immuno Diacetic Acid (HIDA) scan showed adequate hepatic function with non-visualization of intestinal activity even after 48 hours. Liver biopsy showed Extra Hepatic Biliary Atresia (EHBA) with cirrhosis. Pediatric End Stage Liver Disease (PELD) score was 23. He was advised for primary liver transplantation in view of better prognosis in comparison to Kasai procedure and Post Kasai-LT. After completion of liver transplantation work up he was taken up for LDLT.

Mother was the donor. Computed Tomography Liver Angiography (CTLA) of donor revealed non fatty liver with estimated left lateral segment weight of 180 gm with single left hepatic venous outflow, single hepatic artery, single portal vein and single bile duct. The predicted Graft recipient weight ratio (GRWR) was 3.0. The anteroposterior diameter of the graft was appropriately matching the anteroposterior diameter of the abdomen of the baby.

Intraoperative details

The baby underwent LDLT on September 17, 2013. Left lateral segment graft of 232 gm was harvested from the donor. This was 52 gm more than the predicted weight. Graft reduction was not done because of lack of technical expertise at that time. Implantation was done by complete caval cross clamping. Left Hepatic Vein (LHV) was anastomosed to the cava. Reperfusion was done after completion of portal vein anastomosis. Graft hepatic artery was anastomosed to the Left Hepatic Artery (LHA). Intra operative Doppler revealed triphasic outflow with portal flow of 650 ml/min. Biliary reconstruction was done by Roux-en-Y hepatico-jejunostomy (RYHJ). In view of unexpectedly large graft the abdomen could not be closed primarily hence 2-0 proline mesh was used for approximation of sheath for tension free closure. USG liver Doppler done after abdominal closure revealed portal vein thrombosis. Hence the abdomen was immediately

Citation: Naganathan S, Gupta S, Rastogi H (2017) Thrombosed Cavo-Portal Hemi-Transposition Salvaged by Digital Subtraction Angiography and Self Expanding Metallic Stent Deployment-Report of First Case and Review of Literature. J Gastrointest Dig Syst 7: 500. doi: 10.4172/2161-069X.1000500

Page 2 of 3

reopened, portal venous anastomosis dismantled, thrombectomy was done and flow was reestablished. However, there was recurrent portal vein thrombosis after abdominal closure. Hence CPHT was done. Portal flow was adequate. Abdomen was closed with a mesh. USG liver Doppler after abdominal closure revealed good portal flow. Hence the child was shifted to the ICU and electively ventilated overnight.

Post-operative management

Protocol post-operative day (POD)-1: USG liver doppler, showed non-visualization of Hepatic vein and Portal vein, hence urgent CTLA was done which confirmed absent portal venous flow. Hence DSA and stenting of Porto-caval anastomosis was done on September 18, 2013 and portal flow was re-established.

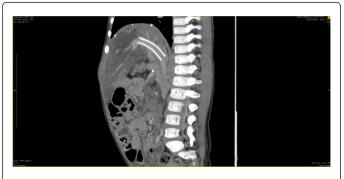

Figure 1: CT scan showing Self Expanding Metallic stent placed in the Cavoportal hemi transposition.

Baby was extubated on POD2. His peak Bilirubin was 2.6 on POD1 and peak INR was 2.9 on POD1. He was allowed orally on POD3. His blood culture was positive for *E. coli* and was sensitive to polymyxin-B. Explant histopathology was suggestive of secondary biliary cirrhosis (SBC) secondary to EHBA. Patient developed diarrhea on POD10 and was managed with anti-diarrheal treatment. He had an episode of acute cellular rejection on POD12. He responded to pulse dose steroids. He was discharged home on 34th POD.

He was on regular follow-up since then. At 30 months post transplantation the child was admitted with an episode of hematemesis. He was managed by Upper Gastrointestinal endoscopy (UGIE) and banding of esophageal varices. On subsequent follow-up (36 months post LT at the time of writing this paper) the child was doing well with good graft liver function.

Result and Discussion

Pediatric LT has higher incidence of technical complications compared to the adult LDLT [5]. Though, with technical perfection most of the transplantation centers have overcome this problem. However, low volume centers continue to have higher complication rates. Large for size syndrome is a clinical situation specific to pediatric liver transplantation [6]. This can lead to difficult abdominal closure and graft compression leading to vascular complications like PVT and HAT. PVT in pediatric LDLT can have multiple etiologies. Some of them are Porto-caval shunts, atretic portal vein, large for size graft, difficult abdominal closure, low perfusion states in the post-operative period and hypercoagulable states [7]. Post LT, PVT is associated with higher mortality rates. Various techniques employed to prevent portal vein thrombosis are hyper-reduction of grafts, having a good outflow of the graft, avoiding primary closure of the abdomen, identification and ligation of shunts if any, anastomosing at the splenic vein + superior mesenteric vein junction so as to have widest possible anastomosis and use of anticoagulation in the post-operative period. In spite of all these preventive measures the portal flow can still be low [8]. In such situations non physiological operations like arterialization of portal vein, Reno-portal anastomosis, cavoportal hemi transposition are employed to salvage the graft. The surgical challenges of pediatric LT are enumerated in Table 1.

Agent	Variables
Recipient	Smaller size portal vein
	Thin walled and atretic vein
	Porto caval shunts
Graft	Large for size graft (GRWR>3)
	Larger size portal vein
Technical	Size mismatch
	Kinking of veins
	Twisting of graft
	Outflow obstruction
	Hepatico-jejunostomy compressing the portal vein
	Tense Abdominal closure.
Systemic	Low perfusion states
	Hypercoagulability

Table 1: Etiology of portal vein thrombosis post liver transplantation in pediatric cases.

In general, there are higher incidence of HAT and large for size syndromes in pediatric transplantation compared to adult LT [2]. The problem which we encountered in our patient was secondary to inadverant Large for size graft. This led to two issues:

1) Inadequate portal flow to perfuse the large graft.

2) Difficult abdominal closure because of mismatch in the size of graft and size of abdominal cavity. In pediatric LT the acceptable maximum limit of GRWR is 3. This is achieved by:

a) Proper donor selection and accurate hepatic volumetry.

b) Intraoperative graft assessment.

c) Graft reduction before retrieval and in the back-table to achieve optimum weight.

In spite of adequate precautions portal flow can still be low [9]. Various surgical techniques are described in the literature to salvage such situation. They are identification and ligation of porto-caval shunts if any, reno-portal shunt, arterio-portal shunt and CPHT [10]. In our case the unexpectedly excess weight of 50 gm in the graft lead to subsequent complications. Thrombosis occurred overnight because of hemodynamic instability. Since the graft had already suffered long warm ischemia times during primary surgery another surgical intervention would have been a huge hit on the recovery of the child. Also in surgical thrombectomy the RYHJ has to be taken down to do

Citation: Naganathan S, Gupta S, Rastogi H (2017) Thrombosed Cavo-Portal Hemi-Transposition Salvaged by Digital Subtraction Angiography and Self Expanding Metallic Stent Deployment-Report of First Case and Review of Literature. J Gastrointest Dig Syst 7: 500. doi: 10.4172/2161-069X.1000500

Page 3 of 3

thrombectomy and revascularization. This may lead to future biliary complications also. Hence, we decided for DSA approach. More over at DSA in addition to thrombolysis a SEMS was also placed. It prevented recurrence of thrombosis.

Conclusion

1) Routine graft reduction to achieve optimum GRWR.

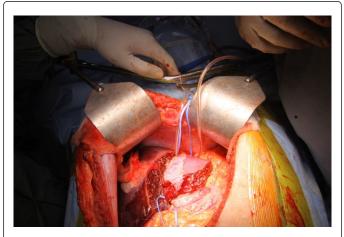

Figure 2: Reduced left lateral segment graft.

2) Flush cutting of portal vein to keep the periportal connective tissue around the vein which acts as a scaffold and prevents twisting and collapsing of the veins.

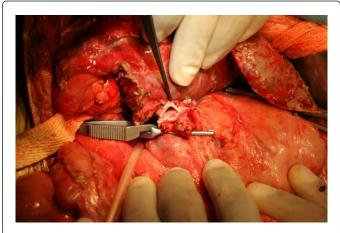

Figure 3: Portal vein divided en-masse in the recipient.

3) Use the right portal vein, left portal vein junction for the anastomosis thereby averting the size mismatch between the donor and recipient portal veins (Figure 3).

We wanted to highlight that even cavoportal anastomosis is not 100% safe against thrombosis but is an effective alternative to tide over the crisis. At 3 years post LT the child is doing well except for persistent portal hypertension. 6 months ago the child presented with an episode of UGIH. It was successfully managed with the UGIE and EVL. Regarding the SEMS it was 10 mm at the time of deployment and is dilatable if needed in the future by means of balloon dilatation.

Thus we conclude from our study that:

1. Portal vein thrombosis incidence is higher in pediatric transplantation than in adult cases.

2. Flawless surgical techniques alone can prevent the problem.

3. CPHT is a good alternative to salvage the situation though not 100% safe.

4. We describe the first case of successful DSA and stenting of thrombosed CPHT.

References

- 1. Chen CC, Hsu LW, Nakano T, Goto S, Chen CL (2014) Elevation of Creactive protein level and its correlation with psychiatric comorbidities in recipients after liver transplantation. Transplant Proc 46: 894-896.
- Abouna GM (2008) Organ shortage crisis: Problems and possible solutions. Transplant Proc 40: 34-38.
- 3. Pillai VG, Chen CL (2016) Living donor liver transplantation in Taiwanchallenges beyond surgery. Hepatobiliary Surg Nutr 5: 145-150.
- Piardi T, Lhuaire M, Bruno O, Memeo R, Pessaux P, et al. (2016) Vascular complications following liver transplantation: A literature review of advances in 2015. World J Hepatol 8: 36-57.
- Orlandini M, Feier FH, Jaeger B, Kieling C, Vieira SG, et al. (2014) Frequency of and factors associated with vascular complications after pediatric liver transplantation. J Pediatr (Rio J) 90: 169-175.
- Akdur A, Kirnap M, Ozcay F, Sezgin A, Ayvazoglu Soy HE, et al. (2015) Large-for-size liver transplant: A single-center experience. Exp Clin Transplant 1: 108-110.
- Millis JM, Seaman DS, Piper JB, Alonso EM, Kelly S, et al. (1996) Portal vein thrombosis and stenosis in pediatric liver transplantation. Transplantation 62: 748-754.
- Lipshutz GS, Patel S, Hiatt JR, Yersiz H, Farmer DG, et al. (2006) Portocaval hemitransposition in pediatric liver transplant recipients: A single-center experience. Liver Transpl 12: 1097-1103.
- Neto JS, Pugliese R, Fonseca EA, Vincenzi R, Pugliese V, et al. (2012) Four hundred thirty consecutive pediatric living donor liver transplants: Variables associated with posttransplant patient and graft survival. Liver Transpl 18: 577-584.
- 10. Gerunda GE, Merenda R, Neri D, Angeli P, Barbazza F, et al. (2002) Cavoportal Hemitransposition: A successful way to overcome the problem of total portosplenomesenteric thrombosis in liver transplantation. Liver Transpl 8: 72-75.