

Hepatic Steatosis Grade I

Roever L* and Diniz ALD

Federal University of Uberlândia, Brazil



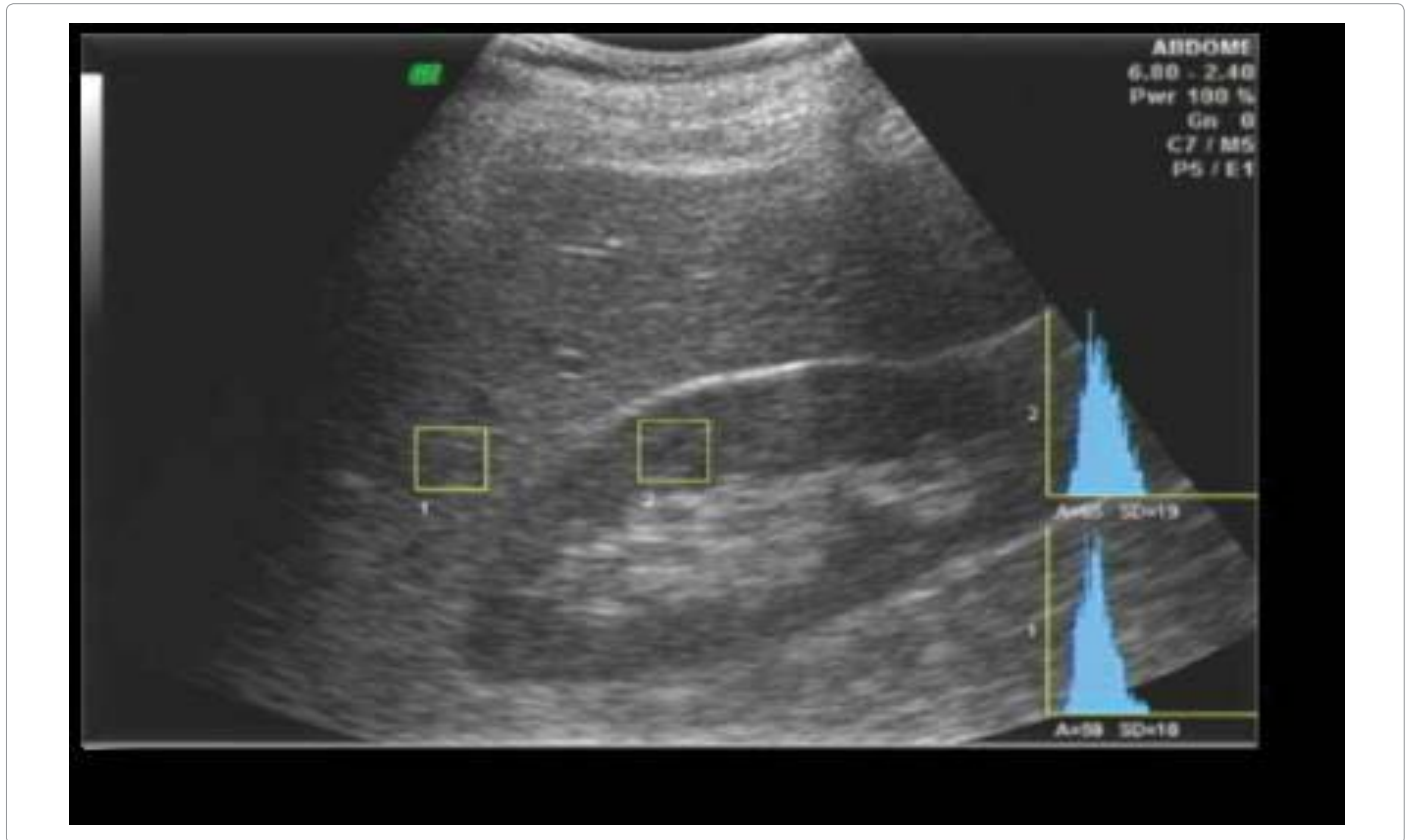

Patient 45 years, normotensive, with normal BMI, asymptomatic. Laboratory assessment showing mild elevation of liver enzymes and gamma-GT. Image longitudinal axis of the right lobe of the liver, right

kidney and liver with evaluation pixel density in relation to kidney, by quantifying the hepatorenal index.

*Corresponding author: Roever L, Department of Clinical Research, Av. Pará, 1720 - Bairro Umuarama, Uberlândia, MG, CEP 38400-902, Brazil, Tel: +553488039878; E-mail: leonardoroever@hotmail.com

Received June 13, 2015; Accepted June 18, 2015; Published June 25, 2015

Citation: Roever L, Diniz ALD (2015) Hepatic Steatosis Grade I. Epidemiol 4: i001. doi:10.4172/2161-1165.1000i001

Copyright: © 2015 Roever L, et al. This is an open-access article distributed under the terms of the Creative Commons Attribution License, which permits unrestricted use, distribution, and reproduction in any medium, provided the original author and source are credited.